

Correction

NEUROSCIENCE

Correction for “Neural language networks at birth,” by Daniela Perani, Maria C. Saccuman, Paola Scifo, Alfred Awander, Danilo Spada, Cristina Baldoli, Antonella Poloniato, Gabriele Lohmann, and Angela D. Friederici, which appeared in issue 38, September 20, 2011, of *Proc Natl Acad Sci USA* (108:16056–16061; first published September 6, 2011; 10.1073/pnas.1102991108).

The authors note that the author name Alfred Awander should instead appear as Alfred Anwander. The corrected author line appears below. The online version has been corrected.

Daniela Perani, Maria C. Saccuman, Paola Scifo, Alfred Anwander, Danilo Spada, Cristina Baldoli, Antonella Poloniato, Gabriele Lohmann, and Angela D. Friederici

www.pnas.org/cgi/doi/10.1073/pnas.1116061108

Neural language networks at birth

Daniela Perani^{a,b,c,1}, Maria C. Saccuman^a, Paola Scifo^{b,c}, Alfred Anwander^d, Danilo Spada^a, Cristina Baldoli^{b,e}, Antonella Poloniato^f, Gabriele Lohmann^g, and Angela D. Friederici^{h,1}

^aFaculty of Psychology, Vita-Salute San Raffaele University, 20132 Milan, Italy; ^bCenter of Excellence for High-Field Magnetic Resonance Imaging (CERMAC), ^cDepartment of Nuclear Medicine, Division of Neuroscience, and Departments of ^eNeuroradiology and ^fNeonatology, San Raffaele Scientific Institute, 20132 Milan, Italy; and ^dCortical Network and Cognitive Function Group and Departments of ^gNeurophysics and ^hNeuropsychology, Max Planck Institute for Human Cognitive and Brain Sciences, 04103 Leipzig, Germany

Edited* by Leslie G. Ungerleider, National Institute of Mental Health, Bethesda, MD, and approved August 5, 2011 (received for review March 1, 2011)

The ability to learn language is a human trait. In adults and children, brain imaging studies have shown that auditory language activates a bilateral frontotemporal network with a left hemispheric dominance. It is an open question whether these activations represent the complete neural basis for language present at birth. Here we demonstrate that in 2-d-old infants, the language-related neural substrate is fully active in both hemispheres with a preponderance in the right auditory cortex. Functional and structural connectivities within this neural network, however, are immature, with strong connectivities only between the two hemispheres, contrasting with the adult pattern of prevalent intrahemispheric connectivities. Thus, although the brain responds to spoken language already at birth, thereby providing a strong biological basis to acquire language, progressive maturation of intrahemispheric functional connectivity is yet to be established with language exposure as the brain develops.

brain activity | newborns | dorsal pathway | ventral pathway

Humans have the unique ability to acquire language. In 1871, Darwin (1) postulated that language is an instinct. The fact that young children acquire language spontaneously when provided with language input already suggests a biological predisposition to acquire language.

Genetic or acquired alteration of the language-relevant neural basis might prevent the normal acquisition and development of language (2–4).

Some support for very early language-related abilities comes from behavioral (5), electrophysiological (6, 7), and optical imaging (8, 9) studies showing that newborns can discriminate between different prosodies and speech sounds already shortly after birth. However, the neuroanatomical basis of these early abilities still needs to be specified.

Neuroimaging with 3-mo-old infants (10, 11) suggests that at this age speech processing is supported by inferior frontal and temporal brain regions similar to adults (12, 13) and, moreover, that in infants these regions are connected by two main fiber bundles: the arcuate fasciculus and the uncinat fasciculus (14). Although Dubois et al. (14) argue for a presence of the arcuate fasciculus at 3 mo, they admit that with their method it was not possible to reconstruct the frontal portion of the tract—that is, the portion that leads into the inferior frontal gyrus (Broca's area). Thus, it is an open issue whether the structural connections between the temporal cortex and Broca's area are present early in life. Structural imaging data from a study of preschool children suggest that this part of the arcuate fasciculus connecting the temporal cortex to Broca's area dorsally matures late and is not adult-like even by the age of 7 y (15).

In adults, a specific neural network supporting the processing of language has been described as involving frontal and temporal brain regions with a clear dominance of the left hemisphere (12, 13, 16). These language-relevant brain areas are connected structurally by major fiber bundles (17, 18) and are, moreover, functionally connected (19, 20). Spoken language, however, carries segmental information such as phonemes and words but also suprasegmental information—namely, prosody indicating

sentence intonation. In adults, functional MRI (fMRI) revealed that suprasegmental information is processed predominantly in the right hemisphere, again involving inferior frontal and temporal regions (21, 22). An adult-like left hemispheric specialization for segmental information and an adult-like right hemispheric preference for suprasegmental information has been demonstrated in 4-y-old children using near-infrared spectroscopy (NIRS) (23). NIRS studies on prosody processing in infants are less straightforward, as they report a dominant right hemispheric temporoparietal activation in 3-mo-old infants for normal compared with flattened speech (24), but a right temporal and temporoparietal dominance for flattened compared with normal speech together with a bilateral prefrontal activation by the age of 10 mo (25). This change in the activation pattern is taken to suggest that on its way to adult mechanisms, prefrontal and right temporoparietal regions start to form a functional relationship by the age of 10 mo.

Thus, although both hemispheres are activated during speech processing in the first months of life, it is an open question as to whether these activations reflect an adult-like neural network for language processing, or whether the connectivities between the activated brain regions within this network are still immature at this early stage, in need of language exposure and brain maturation.

Here, we provide functional and structural data from 2-d-old infants, determining the brain basis of speech processing at birth. To do so we used a unique threefold methodological approach: first, a standard fMRI analysis to define the brain activation as a function of the different speech conditions; second, a low-frequency fluctuation (LFF) analysis of the same dataset to define the language default network with its functional connectivities; and third, diffusion tensor imaging (DTI) to determine the language network's structural connectivities. Note, that the first two analyses reflect important information about brain activation. The first analysis explains only a small portion of the overall variance in the fMRI time signal, whereas a large portion of the variance is accounted for by LFFs (20). Thus, both types of analyses are relevant for the description of the brain activation patterns observed.

Fifteen healthy, full-term, nonsedated Italian newborns participated in the study. Their brain activation was measured shortly after birth (1–3 d) while they listened to a story presented under three different conditions: normal speech with expressive child-directed intonation (normal speech), speech from which the segmental information was removed, leaving the prosody intact (hummed speech), and speech whose prosodic contour

Author contributions: D.P. and A.D.F. designed research; D.P., M.C.S., P.S., D.S., C.B., and A.P. performed research; M.C.S., P.S., A.A., D.S., and G.L. analyzed data; and D.P., M.C.S., and A.D.F. wrote the paper.

The authors declare no conflict of interest.

*This Direct Submission article had a prearranged editor.

¹To whom correspondence may be addressed. E-mail: perani.daniela@hsr.it or angelafr@cbs.mpg.de.

This article contains supporting information online at www.pnas.org/lookup/suppl/doi:10.1073/pnas.1102991108/-DCSupplemental.

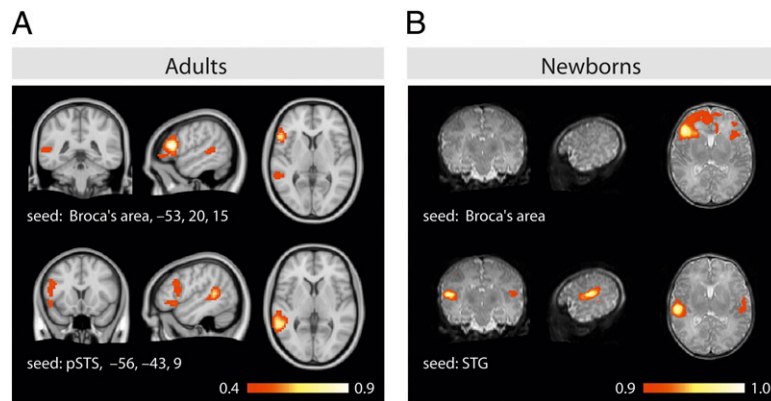

Fig. 3. Functional connectivity results. Correlation value of low-pass-filtered residuals of language experiments in (A) adults and (B) newborns with seeds in Broca's area (*Upper*) and in the posterior superior temporal sulcus (pSTS) and superior temporal gyrus (STG). For adults, Talairach coordinates are given. As no such coordinates are available for newborns' brains, the neuroanatomical location is given.

the premotor cortex (28), whereas others argue for a dorsal pathway that connects the temporal cortex to Broca's area (30). A third view provides evidence for two dorsal connections: a direct one connecting the temporal cortex and Broca's area and an indirect one connecting the temporal cortex via the parietal cortex to a more posterior region in the prefrontal cortex (possibly the premotor cortex) (31). The two dorsal pathways may serve different functions, with the latter supporting auditory-to-motor mappings crucial during early stages of language acquisition (18, 32), and the former supporting the processing of syntactically complex sentences relevant during later stages of language development (15, 26).

Based on our findings, we focused on three possible fiber tracts in the present study: a ventral one [the extreme capsule fiber system (ECFS)] and two dorsal ones [one connecting the temporal cortex with the premotor cortex and one connecting the temporal cortex with the inferior frontal gyrus (Broca's area)]. DTI analyses for the newborns participating in the present study demonstrated that the ventral fiber tract connecting the ventral portion of the inferior frontal gyrus via the ECFS to the temporal cortex was clearly present at birth, as was the dorsal fiber tract connecting the temporal cortex and the premotor cortex. However, in contrast to adults, the dorsal tract connecting the temporal cortex and Broca's area was not yet detectable in newborns (Fig. 4). Thus, the com-

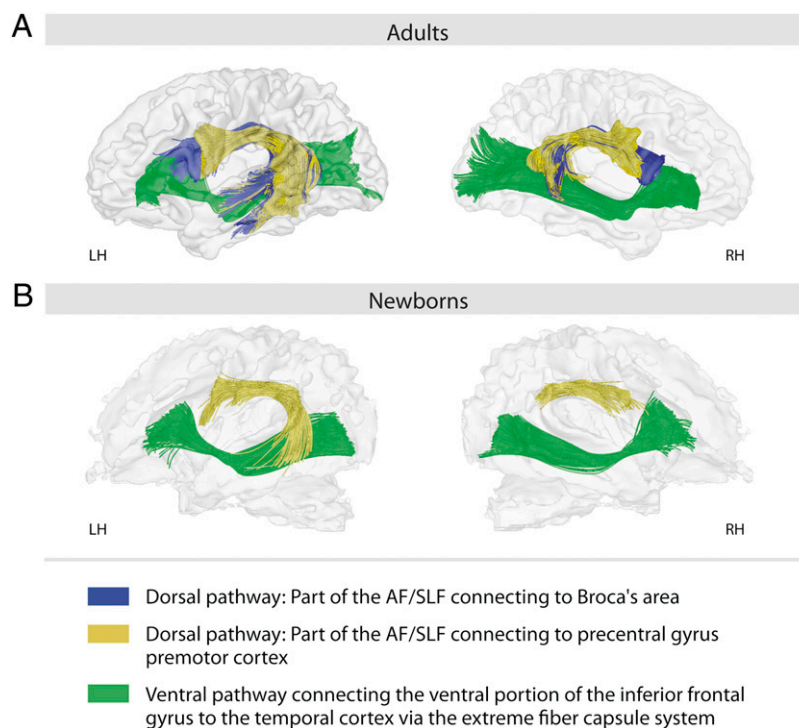

Fig. 4. Structural connectivity results. Fiber tracking of diffusion tensor imaging data for (A) adults and (B) newborns for speech-relevant regions with seed in Broca's area and seed in the precentral gyrus/premotor cortex. Two dorsal pathways are present in adults—one connecting the temporal cortex via the arcuate fasciculus (AF) and the superior longitudinal fasciculus (SLF) to the inferior frontal gyrus, i.e., Broca's area (blue), and one connecting the temporal cortex via the AF and SLF to the precentral gyrus, i.e., premotor cortex (yellow). In newborns, only the pathway to the precentral gyrus can be detected. The ventral pathway connecting the ventral inferior frontal gyrus via the extreme capsule to the temporal cortex (green) is present in adults and newborns.

parison between adults and 2-d-old infants suggests that there are two parallel dorsal pathways from the temporal cortex to the prefrontal cortex via the arcuate fasciculus/superior longitudinal fasciculus (AF/SLF) that mature with a different time course, one terminating in the premotor cortex, developing early as shown here in newborns, and one terminating in Broca's area, developing late. Interestingly, the fiber tracking results suggest that in infants the AF/SLF connecting to the premotor cortex differs between the hemispheres. In the RH it primarily connects to the parietal cortex, whereas in the LH it clearly goes to the temporal cortex.

Discussion

Our results demonstrate that brain regions that are known to be part of the auditory language network in adults (32, 33) and in infants (10, 11, 34)—in particular, the left and right temporal cortices and the left inferior frontal cortex—are also activated in newborns, as a function of speech input. The present fMRI data are the first to show in 2-d-old newborns that the brain regions triggered by speech are similar to those observed somewhat later in life in infants (10, 11, 34), children (35), and adults (12, 13, 21, 33). The relative involvement of the left and the right hemispheric regions appears to be less lateralized in newborns than in adults. At birth, we even found a preponderance in the right primary and secondary auditory cortex for speech input, as shown by the ROI analysis.

The present study reveals that these brain regions were strongly activated in normal speech and to a lesser extent also in hummed speech (carrying only prosodic information; see Fig. 1*A* and *B*, *SI Text*, and Fig. *S1B* for direct comparisons), whereas they were not activated in flattened speech (Fig. 1*C*). The partial overlap in activations between normal speech and hummed speech suggest that newborns are primarily processing phonological information i.e., phonemic and prosodic information both available in normal speech and the latter available in hummed speech, rather than lexical or syntactic information available in normal speech and flattened speech. These fMRI data are, in principle, compatible with findings from studies indicating that newborns have the capacity to distinguish different phonemes (6, 7) and pitch contours (5). The strong overlap of activations for normal and hummed speech in newborns suggests a lack of a hemispheric specialization observed in children and adults, with a left hemispheric dominance for segmental information (phonemes, syllables, morphemes, and words) and a right hemispheric dominance for suprasegmental (prosodic) information (21, 23). In fact, the whole-brain fMRI analysis indicates that newborns process hummed speech and normal speech in a similar neural network, even if less extended for hummed speech. One possible explanation for the present data are that hummed speech is still processed as a human voice/articulatory product, but is perceived to be less natural, thereby leading to reduced activations in the left hemisphere.

In addition to the whole-brain analysis discussed so far, an ROI analysis focusing on the primary and secondary auditory cortices in the left and the right hemisphere was conducted (see ROI analysis and Fig. 2). This analysis revealed that specifically for the processing of normal speech, more activation was present in the right compared with the left auditory cortex. This is an interesting finding, because although a bilateral activation with an extended left and right hemispheric involvement was observed in the whole-brain analysis, the ROI analysis indicates that the right primary and secondary auditory cortex is recruited more strongly than the left auditory cortex. This finding suggests a higher reliance on prosodic than segmental information during speech processing in newborns. Such an interpretation would be compatible with optical imaging data reported for 3-mo-olds (24); moreover, it is reminiscent of a comparable right-predominant activation in primary and secondary auditory cortex when newborns listen to music (36). Together, our results suggest that very early in life, speech processing and music pro-

cessing rely partially on the same neural substrates in the right auditory cortex.

However, the full brain activation pattern for speech in newborns (present study) shows similarities and differences from the pattern reported for newborns while hearing music (36). Crucially, in both studies, the activations at birth were not confined to primary and secondary auditory cortices but extended toward higher associative brain areas, for music being associated with a highly predominant overall right hemispheric activation (36), and for language showing an extended bilateral hemispheric involvement (present study).

A recent study with 2-mo-olds comparing speech and music processing directly (34), also reported differences in the neural networks processing speech and music, but with a left hemispheric dominance for speech and bilateral activation for music (34). It may well be that the more clearly expressed left hemispheric involvement in 2-mo-old infants compared with newborns is due to developmental age. An increase in language lateralization toward the left hemisphere as a function of age from childhood to adolescence has been also reported in earlier studies (35, 37–39).

Alterations of speech characteristics as in the present fMRI experiment for flattened speech did not lead to significant activations, suggesting that the newborn's brain is not sensitive to speech that lacks the fully fledged set of characteristics of normal spoken language, thereby rendering it biologically invalid. Pitch violations and sensory dissonance in music excerpts, as in Perani et al. (36), similarly led to a profound reduction of BOLD signal changes. This finding is noteworthy because it corresponds with the finding that a newborn's brain can adapt its neurophysiology to specific biological input, which makes learning from experiences possible (40). This adaptation is arguably crucial for language acquisition.

Both our functional and structural connectivity analyses of 2-d-old infants suggest a strong interhemispheric connectivity between the left and the right temporal region and between the left and the right frontal regions, respectively. This strong functional interhemispheric connectivity pattern in newborns contrasts with the strong intrahemispheric functional connectivities between left frontal and temporal regions observed in adults using an identical analysis (20). The present observation is in line with the results of recent studies on the resting functional architecture of the infant brain (41–43) compared with the adult brain (42). Using resting-state fMRI data, it has been shown that, in contrast to adults, the functional network in infants includes primarily local sensorimotor, auditory, and visual networks rather than distributed networks involving long-range connectivities (42). Here, we show that interhemispheric connections exist and function during language processing from birth, guaranteeing interplay between the two hemispheres' neural competences. The intrahemispheric functional connections, in contrast, are not yet well developed. Thus, the interhemispheric interactions might be a primary and important facet of the developing brain, allowing the activity generated by both hemispheres to be coordinated and integrated, possibly leading to the adult pattern of hemispheric lateralization.

Our analyses of the structural connectivities with the same group of newborns focused on the fiber tracts that connect language-relevant brain areas identified in adults (11, 18, 26, 28)—namely, one ventral pathway connecting the ventral inferior frontal gyrus with the anterior and middle portions of the superior temporal cortex via the extreme capsule, and two parallel dorsal fiber tracts via the arcuate fasciculus and the superior longitudinal fasciculus (17, 18, 27, 28), one connecting the mid-to-posterior superior temporal cortex with the premotor cortex and one connecting the temporal cortex with Broca's area. It has been discussed that the latter two may serve different functions, with the former supporting auditory-to-motor mapping (18, 29,

31) and the latter supporting the processing of sentence syntax (15, 17). The present DTI analyses of newborns show that the ventral fiber tract is clearly present at birth, as is a dorsal fiber tract connecting the temporal cortex and the premotor cortex. However, in contrast to adults, a dorsal pathway connecting the temporal cortex and Broca's area is not yet detectable in newborns (Fig. 4). These findings are in line with the assumption that there are two dorsal pathways in the adult, with the dorsal pathway that connects the temporal cortex to the inferior frontal gyrus (Broca's area) maturing late. The present data are in agreement with DTI studies with infants aged 1–4 mo (14, 44), showing that the arcuate fasciculus develops late. These studies suggest that at the age of 2 d, the myelinated fibers of the arcuate fasciculus bundle do not extend to the inferior frontal gyrus, but only to the premotor cortex. This latter connection allows sensory-to-motor mapping, which is most relevant for early language development because it guarantees sensory-motor feedback during the infant's babbling phase during the first months of life.

The present multidimensional approach provides a unique view on the functional neuroanatomical prerequisites of human language faculty. Our results show that at birth, the infant is equipped with a brain in which regions in the frontal and temporal cortex are activated as a function of language input. The early propensities in the way the auditory nervous system processes sound information may antedate birth and are also influenced by external auditory input during the gestational period (45).

The temporal cortex processes speech, but only when the acoustic parameters are in a biological valid form—that is, when speech is normal but not when artificially flattened. The temporal cortices in the left and the right hemispheres perform this process in concert, as indicated by the functional connectivity data. The frontal cortices are also functionally interconnected, but it is not yet clear what they contribute to the process of speech perception. Structurally, the temporal cortex is connected to the premotor cortex, stronger in the left hemisphere than in the right hemisphere, providing a good basis for sensory-to-motor mappings as needed for later language acquisition (32). The lack of a structural connection between the temporal cortex and Broca's area, as well as the lack of functional connectivity between these regions in the left hemisphere in newborns compared with adults, suggests that language acquisition might depend to a large extent on the development of intrahemispheric functional connections between language-relevant brain regions, which cooccur with the maturation of crucial connecting fiber tracts and exposure to language. Thus, even though the basic components of the neural language substrate, involving inferior frontal and temporal cortices interconnected across hemispheres, are present and active at birth, further development of functional connectivity and maturation of intrahemispheric fiber bundles are necessary to fully establish a highly specialized language system, crucially including lexical and syntactic competence once matured.

Beyond this fundamental finding, our results provide evidence useful for understanding developmental language disorders that might be caused by the disconnection of language-relevant brain regions and the consequent lack of proper functional connectivity during brain maturation.

Methods

Participants. *Newborns.* Fifteen healthy, full-term, nonsedated newborns (seven girls, eight boys; Apgar score ≥ 8) within the first 3 d of life participated in the study. Gestation and birth histories were normal for all subjects. Subjects' immediate family members were predominantly right-handed (80% right-handed) (46), with no history of learning disabilities or psychiatric and neurological disorders, and of monolingual Italian background. Parents gave written consent in accordance with the procedures approved by the Ethical Committee of the San Raffaele Scientific Institute, and by the Ethics Review Board of the New and Emerging Science and Technology in the Sixth Framework Program (FP6) of the European Union.

Adult control group. For details concerning the adult control group for LFF and DTI analysis, consult respective sections below.

Stimuli. A fairy tale (Goldilocks, adapted for preschoolers) served as stimulus material in this study. A digital recording of a female native Italian speaker was made with a high-quality microphone (Neumann KMS104) in an anechoic chamber. The story was presented to the newborns in three different conditions: either as continuous speech, with expressive, child-directed intonation (set 1, normal speech), with the formants not audible (set 2, hummed speech), or with the variations in the fundamental frequency excluded (set 3, flattened speech). See *SI Text* for details.

fMRI Analysis. See *SI Text* for fMRI procedure, fMRI preprocessing analysis, and fMRI group analysis.

A block design was used to maximize statistical power with 21-s blocks alternating between voice conditions and silence in a pseudorandom order, so that two versions of the same excerpt never followed each other, for a total scan time of 8 min and 3 s. Two identical 8-min and 3-s sequences were presented. Images were processed within the framework of the GLM in AFNI (<http://afni.nimh.nih.gov/>) (47).

LFF Analysis. LFF analysis was done using the software package LIPSIA (48). See *SI Text* for details.

DTI Analysis. *Newborn group.* Diffusion MR images were acquired after the fMRI scans in the same imaging session using a DTI echo planar imaging (EPI) sequence with a voxel size of $1.406 \times 1.406 \times 2 \text{ mm}^3$ covering the whole brain (40 axial slices).

Adult control group. DTI data from nine healthy students were acquired on a whole-body 3T Magnetom Trio scanner (Siemens). See *SI Text* for complete details.

DTI Fiber Tracking. Anatomical connectivity in brain white matter was investigated by fiber tracking to compute the connectivity between cortical brain areas from the diffusion tensor maps (27). Mean DTI data averaged for the group of newborns and adults were examined by whole-brain deterministic fiber tracking. Therefore, the preprocessed diffusion images for each group were aligned by nonlinear registration (49) implemented in LIPSIA (48) and combined to one dataset. A diffusion tensor was fitted to the combined data, resulting in one averaged diffusion tensor of each voxel in each group. In this way, the averaging was integrated implicitly into the tensor fitting procedure to avoid averaging of diffusion tensors. The fiber tracking algorithm used the entire diffusion tensor to deflect the estimated fiber trajectory as implemented in MedINRIA according to Fillard et al. (50). See *SI Text* for complete details.

ACKNOWLEDGMENTS. We thank the parents who graciously agreed to have their infants participate in the study. This work was supported by a grant from the Fondazione Mariani (to D.P.) and by the European Union Project BrainTuning (FP6-2004 NEST-PATH-028570).

1. Darwin CR (1871) *The Descent of Man, and Selection in Relation to Sex* (John Murray, London).
2. Bishop DV (2009) Genes, cognition, and communication: Insights from neurodevelopmental disorders. *Ann N Y Acad Sci* 1156:1–18.
3. Lai CSL, Fisher SE, Hurst JA, Vargha-Khadem F, Monaco AP (2001) A *forkhead*-domain gene is mutated in a severe speech and language disorder. *Nature* 413: 519–523.
4. Hécaen H (1976) Acquired aphasia in children and the ontogenesis of hemispheric functional specialization. *Brain Lang* 3:114–134.
5. Mehler J, et al. (1988) A precursor of language acquisition in young infants. *Cognition* 29:143–178.
6. Cheour-Luhtanen M, et al. (1995) Mismatch negativity indicates vowel discrimination in newborns. *Hear Res* 82:53–58.
7. Dehaene-Lambertz G, Pena M (2001) Electrophysiological evidence for automatic phonetic processing in neonates. *Neuroreport* 12:3155–3158.
8. Peña M, et al. (2003) Sounds and silence: An optical topography study of language recognition at birth. *Proc Natl Acad Sci USA* 100:11702–11705.
9. Gervain J, Nespor M, Mazuka R, Horie R, Mehler J (2008) Bootstrapping word order in prelexical infants: A Japanese-Italian cross-linguistic study. *Cognit Psychol* 57:56–74.
10. Dehaene-Lambertz G, Dehaene S, Hertz-Pannier L (2002) Functional neuroimaging of speech perception in infants. *Science* 298:2013–2015.
11. Dehaene-Lambertz G, et al. (2006) Functional organization of perisylvian activation during presentation of sentences in preverbal infants. *Proc Natl Acad Sci USA* 103: 14240–14245.
12. Perani D, et al. (1996) Brain processing of native and foreign languages. *Neuroreport* 7:2439–2444.

13. Binder JR, et al. (2000) Human temporal lobe activation by speech and nonspeech sounds. *Cereb Cortex* 10:512–528.
14. Dubois J, Hertz-Pannier L, Dehaene-Lambertz G, Cointepas Y, Le Bihan D (2006) Assessment of the early organization and maturation of infants' cerebral white matter fiber bundles: A feasibility study using quantitative diffusion tensor imaging and tractography. *Neuroimage* 30:1121–1132.
15. Brauer J, Anwander A, Friederici AD (2011) Neuroanatomical prerequisites for language functions in the maturing brain. *Cereb Cortex* 21:459–466.
16. Friederici AD, Alter K (2004) Lateralization of auditory language functions: A dynamic dual pathway model. *Brain Lang* 89:267–276.
17. Friederici AD, Bahlmann J, Heim S, Schubotz RI, Anwander A (2006) The brain differentiates human and non-human grammars: functional localization and structural connectivity. *Proc Natl Acad Sci USA* 103:2458–2463.
18. Saur D, et al. (2010) Combining functional and anatomical connectivity reveals brain networks for auditory language comprehension. *Neuroimage* 49:3187–3197.
19. Tyler LK, Marslen-Wilson W (2008) Fronto-temporal brain systems supporting spoken language comprehension. *Philos Trans R Soc Lond B Biol Sci* 363:1037–1054.
20. Lohmann G, et al. (2010) Setting the frame: The human brain activates a basic low-frequency network for language processing. *Cereb Cortex* 20:1286–1292.
21. Meyer M, Alter K, Friederici AD, Lohmann G, von Cramon DY (2002) fMRI reveals brain regions mediating slow prosodic modulations in spoken sentences. *Hum Brain Mapp* 17:73–88.
22. Gandour J, et al. (2004) Hemispheric roles in the perception of speech prosody. *Neuroimage* 23:344–357.
23. Wartenburger I, et al. (2007) The processing of prosody: Evidence of interhemispheric specialization at the age of four. *Neuroimage* 34:416–425.
24. Homae F, Watanabe H, Nakano T, Asakawa K, Taga G (2006) The right hemisphere of sleeping infant perceives sentential prosody. *Neurosci Res* 54:276–280.
25. Homae F, Watanabe H, Nakano T, Taga G (2007) Prosodic processing in the developing brain. *Neurosci Res* 59:29–39.
26. Friederici AD (2009) Pathways to language: Fiber tracts in the human brain. *Trends Cogn Sci* 13:175–181.
27. Anwander A, Tittgemeyer M, von Cramon DY, Friederici AD, Knösche TR (2007) Connectivity-based parcellation of Broca's area. *Cereb Cortex* 17:816–825.
28. Saur D, et al. (2008) Ventral and dorsal pathways for language. *Proc Natl Acad Sci USA* 105:18035–18040.
29. Rauschecker JP, Scott SK (2009) Maps and streams in the auditory cortex: Nonhuman primates illuminate human speech processing. *Nat Neurosci* 12:718–724.
30. Kelly C, et al. (2010) Broca's region: Linking human brain functional connectivity data and non-human primate tracing anatomy studies. *Eur J Neurosci* 32:383–398.
31. Catani M, Jones DK, ffytche DH (2005) Perisylvian language networks of the human brain. *Ann Neurol* 57:8–16.
32. Hickok G, Poeppel D (2007) The cortical organization of speech processing. *Nat Rev Neurosci* 5:393–402.
33. Friederici AD (2002) Towards a neural basis of auditory sentence processing. *Trends Cogn Sci* 6:78–84.
34. Dehaene-Lambertz G, et al. (2010) Language or music, mother or Mozart? Structural and environmental influences on infants' language networks. *Brain Lang* 114:53–65.
35. Brauer J, Friederici AD (2007) Functional neural networks of semantic and syntactic processes in the developing brain. *J Cogn Neurosci* 19:1609–1623.
36. Perani D, et al. (2010) Functional specializations for music processing in the human newborn brain. *Proc Natl Acad Sci USA* 107:4758–4763.
37. Holland SK, et al. (2001) Normal fMRI brain activation patterns in children performing a verb generation task. *Neuroimage* 14:837–843.
38. Szaflarski JP, Holland SK, Schmithorst VJ, Byars AW (2006) fMRI study of language lateralization in children and adults. *Hum Brain Mapp* 27:202–212.
39. Brauer J, Neumann J, Friederici AD (2008) Temporal dynamics of perisylvian activation during language processing in children and adults. *Neuroimage* 41:1484–1492.
40. Fifer WP, et al. (2010) Newborn infants learn during sleep. *Proc Natl Acad Sci USA* 107:10320–10323.
41. Fransson P, Åden U, Blennow M, Lagercrantz H (2010) The functional architecture of the infant brain as revealed by resting-state fMRI. *Cereb Cortex* 21:145–154.
42. Fair DA, et al. (2009) Functional brain networks develop from a "local to distributed" organization. *PLOS Comput Biol* 5:e1000381.
43. Homae F, et al. (2010) Development of global cortical networks in early infancy. *J Neurosci* 30:4877–4882.
44. Dubois J, et al. (2008) Asynchrony of the early maturation of white matter bundles in healthy infants: Quantitative landmarks revealed noninvasively by diffusion tensor imaging. *Hum Brain Mapp* 29:14–27.
45. Draganova R, Eswaran H, Murphy P, Lowery C, Preissl H (2007) Serial magnetoencephalographic study of fetal and newborn auditory discriminative evoked responses. *Early Hum Dev* 83:199–207.
46. Oldfield RC (1971) The assessment and analysis of handedness: The Edinburgh inventory. *Neuropsychologia* 9:97–113.
47. Cox RW, Jesmanowicz A (1999) Real-time 3D image registration for functional MRI. *Magn Reson Med* 42:1014–1018.
48. Lohmann G, et al. (2001) LIPSIA—a new software system for the evaluation of functional magnetic resonance images of the human brain. *Comput Med Imaging Graph* 25:449–457.
49. Thirion J-P (1998) Image matching as a diffusion process: An analogy with Maxwell's demons. *Med Image Anal* 2:243–260.
50. Fillard P, Pennec X, Arsigny V, Ayache N (2007) Clinical DT-MRI estimation, smoothing, and fiber tracking with log-Euclidean metrics. *IEEE Trans Med Imaging* 26:1472–1482.